# **Mesenchymal Stem Cells for Perianal Crohn's Disease**

#### Amy L. Lightner, Ana María Otero Piñeiro

Digestive Disease Surgical Institute, Cleveland Clinic, Department of Colorectal Surgery, Cleveland, United States of America

#### ABSTRACT

Unfortunately, perianal fistulizing Crohn's disease (CD) is notoriously difficult to cure. The ulceration and inflammation in CD which leads to fistulizing disease is the likely reason fistulas are notoriously difficult to treat. Most studies which evaluated the efficacy of mesenchymal stem cells (MSCs) in perianal CD had small sample sizes, which warranted wider clinical trials. Some of the available data were case reports, small case series or single arm small studies. The largest pivotal trial published to date which evaluated efficacy and safety of MSCs in perianal fistulas in CD was entitled the Adipose Derived Mesenchymal Stem Cells for Induction of Remission in Perianal Fistulizing Crohn's disease trial. MCS administration retains a high potential value in the treatment of perianal CD.

Keywords: Perianal fistula, mesenchymal stem cell, Crohn's diseas

### Introduction

Crohn's disease (CD) is a chronic inflammatory disease of the gastrointestinal tract of unknown etiology, which continues to increase in incidence for unknown reasons, resulting in a significant burden to the healthcare system.<sup>12</sup> CD is characterized by persistent transmural inflammation anywhere along the gastrointestinal tract with a chronic remitting and relapsing behavior, which leaves patients on chronic immunosuppression and recurrent operations to treat the disease symptoms, but neither are curative for the disease. Perianal CD, present in over 25% of patients with CD, is notoriously difficult to treat with currently available biologics and surgical procedures. These patients experience significant morbidity due to pain, persistent drainage, recurrent perianal sepsis, and ongoing need to access medical care, resulting in increased costs<sup>21</sup> and impaired quality of life.<sup>2</sup>

Unfortunately, perianal fistulizing CD is extremely difficult to cure with 37% of patients experiencing refractory disease.<sup>3</sup> As a result, patients cycle through numerous immunosuppressive medications that can have significant side effects, and more than 90% undergo multiple surgical interventions<sup>4</sup> putting them at risk of incontinence.<sup>5</sup> While up to 64% can achieve fistula healing with optimized tissue flaps<sup>5</sup> the majority of patients cannot have a flap constructed, and 40% of patients are left with active disease, facing a lifetime of debilitating morbidity or, alternatively, a proctectomy.<sup>6,7</sup> The current ineffective treatment paradigm leaves patients with incontinence, chronic narcotics, lost jobs, increased risk of opportunistic infection from biologics and increased incontinence from surgical intervention, and significantly impaired quality of life in thousands of patients. This dismal picture has spurred significant interest in investigating better treatment options that have the potential for improved efficacy without a risk of incontinence.

# Mesenchymal Stem Cells for Perianal Fistulas

The ulceration and inflammation in CD that leads to fistulizing disease is the likely reason fistulas are notoriously difficult to treat.<sup>8</sup> The successful use of mesenchymal stem cells (MSCs) for the treatment of a refractory rectovaginal fistula in the setting of CD was first reported in 2003.<sup>13</sup> These promising results generated a wave of phase I,<sup>14,19</sup> phase II<sup>14,20,21</sup> and phase III<sup>20</sup> trials to study the safety and efficacy of using MSCs to treat perianal CD. Despite the heterogeneity in protocols using allogeneic<sup>14,16,19,20</sup> or autologous MSCs<sup>13-15,17,18,21,22</sup> derived from both bone marrow<sup>19,22</sup> or adipose tissue, <sup>13,16-18,20</sup> administered at various doses, delivered as a singular or repeated injection, and delivered with<sup>16,17,20</sup> or without scaffolding,<sup>19,23</sup> the results of all completed trials have been encouraging with regard to both safety and efficacy (Table 1).



Address for Correspondence: Amy L. Lightner, MD,

Received: 25.10.2021 Accepted: 27.12.2021

©Copyright 2022 by Turkish Society of Colon and Rectal Surgery Turkish Journal of Colorectal Disease published by Galenos Publishing House.

Digestive Disease Surgical Institute, Cleveland Clinic, Department of Colorectal Surgery, Cleveland, United States of America E-mail: Lightna@ccf.org ORCID ID: orcid.org/0000-0002-5713-5374

Name of study	Type of study	Location	Patients with CD <sup>#</sup>	Intervention
García-Olmo et al. <sup>13</sup>	Case report	Spain	1	Local injection of stem cells
García-Olmo et al. <sup>17</sup>	Phase I, open label, single arm	Spain	4	Local injection of 3x10 <sup>6</sup> million MSC
García-Olmo et al. <sup>18</sup>	Phase IIb, open label, double arm, randomized	Spain	14	Local injection of $2 \times 10^6$ MSC plus fibrin glue as compared to fibrin glue alone; second dose of $4 \times 10^6$ MSC if fistula healing was not seen at 8 weeks
Cho et al. <sup>15</sup>	Phase I, open label, single arm	Korea	10	$1x10^{7}$ , $2x10^{7}$ , $4x10^{7}$ , cells/mL based on the size of the fistula (total of 3-40x10 <sup>7</sup> cells)
Lee et al. <sup>14</sup>	Phase II, open label, single arm	Korea	33	$3x10^7$ or $6x10^7$ cells per 1 cm of fistula length; average number of $15.8x10^7$ cells), followed by a second injection of 1.5 times more cells (average number of $19.1x10^7$ cells) if fistula closure was not complete at 8 weeks
Cho et al. <sup>21</sup>	Phase II extension of Lee phase II	Korea	24	$9-42 \times 10^7$ cells based on length of fistula tract
Ciccocioppo et al. <sup>22</sup>	Open label, single arm	Italy	10	1.5 to 3x10 <sup>7</sup> MSC every 4 weeks until an improvement was obtained or when autologous MSCs were no longer available (2-5 injections)
de la Portilla et al.	Phase I/IIa open label, single arm	Spain	24	Local injection of $2x10^6$ MSCs; second injection of $4x10^6$ if unhealed at 14 weeks
Panes et al. <sup>20</sup>	Phase III, RCT	Europe/Israel	212	Local injection of stem cells
Molenkijk et al. <sup>19</sup>	Open label, 4 arms	Netherlands	21	n=5 in 10 <sup>7</sup> MSC dose (G1) n=5 in 3x10 <sup>7</sup> MSC dose (G2) n=5 in 9x10 <sup>7</sup> MSC dose (G3) n=6 in placebo (G4)
Dietz et al. <sup>16</sup>	Phase I, open label, single arm	USA	12	20 million cells on a GORE Bio A Plug
Panes et al. <sup>23</sup>	Phase III, RCT	Europe/Israel	212	Local injection of stem cells
Barnhoon	Phase I	Europe	15	Local injection of stem cells

## Table 1. Summary of prior studies of mesenchymal stem cells for perianal Crohn's disease

RCT: Randomized controlled trial, MSC: Mesenchymal stem cell, MRI: Magnetic resonance imaging, SAE: Serious adverse event, AE: adverse event, TEAEs: Treatment-emergent adverse event, CD: Crohn's disease

Type and source of stem cells	Outcome	Results	Use of MRI	Adverse events
Autologous, adipose tissue	Complete epithelialization of external opening	Fistula healed in 1 week, no recurrence till 3 months post treatment	No	None
Autologous, adipose tissue	Complete epithelialization of external opening	3 of 4 rectovaginal or perianal fistula (75%) at 8 weeks	No	None
Autologous, adipose tissue	Complete epithelialization of external opening	5 of 7 fistulas (71%) in MSC versus 1 of 7 fistulas (14%) healed in fibrin glue alone at 8 weeks	No	15 non-serious AE; 4 serious AE, 1 related to MSCs (perinala abscess)
Autologous, adipose tissue	Complete epithelialization of external opening	3 of 10 patients (30%) had complete healing at 8 weeks post treatment; sustained at 8 months	No	13 AE were reported in seven patients (70%); 3 SAE in 2 patients (20%, one related with seton placement
Autologous, adipose tissue	Complete epithelialization of external opening	27 of 33 patients (82%) had complete healing at 8 weeks; 88% sustained closure at one year	No	28 AE, all unrelated to MSC; 1 SAE unrelated to MSC
Autologous, adipose tissue	Complete epithelialization of external opening	20 of 24 patients (83%) had sustained closure at two years	No	53 AE, all unrelated to MSC
Autologous, adipose	No drainage on clinical exam as well as healed on MRI	6 of 9 patients (67%) with complete closure at 8 weeks; all sustained closure at one year	Yes	No adverse events
Allogeneic, adipose tissue	absence of drainage and complete epithelization, plus absence of collections measured by MRI	5 out of 18 fistulas (28%) closed at 24 weeks post treatment. 7 out of 18 patients (47%) had closure of external openings at 24 weeks post treatment.	Yes	Four SAE (three anal abscesses and one uterine leimyoma), so the group concluded the treatment had an acceptable safety profile
Allogeneic, adipose tissue	Absence of drainage and <2 cm fluid collection on MRI	50% (n=53 of 107) healed in the MSC group compared with 34% (n=36 of 105, p=0.024) at 24 weeks	Yes	Overall, 68 (66%) in treatment, 66 in placebo (65%); SAE in 18 (17%) and 14 (14%), majority anal abscess
Allogeneic, adipose	Absence of drainage and <2 cm fluid collection	12-week fistula healing: G1: 2/5 G2: 4/5 G3: 1/5 G4:2/6	Yes	50 AE, most common was common cold, 4 abscesses
Autologous adipose tissue on matrix	Absence of drainage and improvement in Van Assche score on MRI	10 of 12 patients with healing at 6 months (83%)	Yes	No adverse events
Allogeneic, adipose tissue	Absence of drainage and <2 cm fluid collection on MRI	57% (n=49 of 86) healed in the MSC group compared with 39% (n=33 of 84, p=0.021) at 52 weeks	Yes	Most common anal pain/ abscess, study withdraw <10% related to TEAEs
Allogeneic, bone marrow tissue	Absence of drainage and <2 cm fluid collection on MRI	13/15 (87%) available for 4-year f/u. healing maintained from 1-year results	Yes	No increased adverse events from 1-year results

# Mechanism of Action of Mesenchymal Stem Cells

While the exact mechanism of MSCs in treating CD remains unknown, it is well established that MSCs exist in almost all tissues<sup>24-26</sup> and are believed to reduce exacerbated inflammation due to their intrinsic immunomodulatory properties. Recently, success of MSCs in treating severe inflammatory disorders, such as graft-versus-host disease<sup>27,28</sup> systemic lupus erythematosus,<sup>29</sup> myocardial infarction,<sup>30</sup> multiple sclerosis<sup>31</sup> and CD,<sup>17</sup> has highlighted the therapeutic benefit of the immunomodulatory characteristics of MSCs.32-34 These immunomodulatory properties are carried out through three important steps: 1) migration to sites of active inflammation or tissue injury;<sup>35-37</sup> 2) secretion of anti-inflammatory molecules, such as interleukin-10, hepatocyte growth factor, transforming growth factor-beta-1<sup>38</sup>, and indoleamine 2,3-dioxygenase;<sup>39</sup> and 3) paracrine signaling to nearby cells to maintain the local anti-inflammatory environment (Figure 1).40,41 By influencing cytokine secretion profiles,<sup>42</sup> MSCs can modulate the function of various immune cell types including lymphocytes, dendritic cells and macrophages.43 Significant and specific for CD is the ability of MSCs to upregulate a CD4<sup>+</sup> T-cell subset of regulatory T-cells (Tregs), a cell type known to be deficient in CD.<sup>25,44</sup> It has been well established that the depletion of Tregs and imbalance of Tregs with T-effector cells plays a key role in the pathogenesis of CD.45,46 Therefore, the ability of MSCs to upregulate Tregs, migrate to sites of inflammation,<sup>47</sup> and dampen immune responses underscores the escalating interest in using MSCs to treat CD.48-52

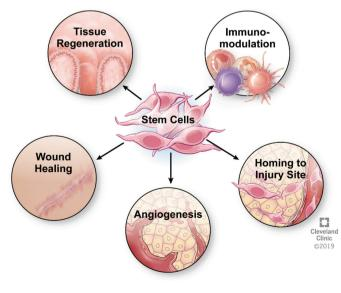

**Figure 1**. Mechanism of action of MCS *MSC: Mesenchymal stem cell* 

# Application and Results of MSC in Perianal Fistulizing Crohn's Disease

Indications for the use of MSCs in perianal CD are mostly confined to fistulas. This is described in the label of the commercially approved product available in Europe (Alofiselä, Darvadstrocel, Takeda Pharma A/S, Taastrup, Denmark). According to the label, the product is indicated for treatment of complex perianal fistulas in adult patients with non-active/mildly active luminal CD, when fistulas have shown an inadequate response to at least one conventional or biologic therapy.<sup>53,64</sup> The product needs to be used after surgical conditioning of the fistula, with curettage of the track and closure of the internal opening with a stitch. Despite this, there is a rationale for injection of MSCs in other situations. After commercial approval, indications for the use of stem cells in perianal CD in other phenotypes will probably be explored further, for example in rectovaginal fistulas or persistent ulcers.19

Most studies, which have evaluated the efficacy of MSCs in perianal CD, had small sample sizes, which warranted wider clinical trials. Some of the available data were case reports, small case series or single arm small studies. The largest pivotal trial published to date which evaluated efficacy and safety of MSCs in perianal fistulas in CD was entitled the Adipose Derived Mesenchymal Stem Cells for Induction of Remission in Perianal Fistulizing Crohn's Disease (ADMIRE-CD) trial.<sup>20</sup> The trial was a randomized, double-blind, placebo-controlled study that tested Cx601, a 24 mL solution with 120 million expanded adipose-derived MSCs in CD fistulas. Each vial of the product had 30 million cells, and a total of four vials of the product was used in each case. The main inclusion criterion was patients with inactive or mildly active luminal CD (CDAI of 220 or less) with associated complex perianal fistulas. Patients with active proctitis, rectal stenosis, ileostomies, colostomies and rectovaginal fistulas were excluded.

All patients had a previous surgical procedure under anesthesia, with curettage of the fistula tract(s) and seton placement, if needed (two weeks before the injection of the drug). In the main surgical procedure, an unblinded surgeon injected the MSC preparation or placebo saline solution (randomized in a 1:1 ratio) in the internal opening and close to the fistula tracts, after simple closure of the internal opening with stitches. The surgeon had to be unblinded as there were evident differences between the compound and saline solution in the pre-filled syringes.

The main objective of the study was to analyze combined remission (clinical closure of all treated external openings draining initially at baseline, and the absence of collections with more than 2 cm, confirmed by [magnetic resonance imaging (MRI)] after 24 weeks, performed by blinded gastroenterologists and radiologists.

A total of 107 patients had Darvadstrocel injections and 105 had saline injections, as a control group. After 24 weeks, more patients in the Darvadstrocel group exhibited combined remission as compared to controls [53/107 (50%) versus 36/105 (34%), respectively; with a delta of 15.2% and 97.5% confidence interval 0.2-30.3; p=0.024]. Clinical remission alone (closure of 100% of external openings) was observed in 57% of the Darvadstrocel/Cx601 patients as compared to 41% of placebo (p=0.064). Clinical response was another secondary endpoint (closure of 50% of the fistula openings) and it was observed in 71% of the Darvadstrocel group as compared to 53% of placebo patients (p=0.054). Results are illustrated in Figure 2. In terms of safety, a total of 66% (68/103) of patients in the Darvadstrocel group and 65% (66/102) in control group had post-treatment adverse events, with proctalgia, anal abscess and nasopharyngitis being the most common. Treatment-related adverse effects were found in 17% in the study group as compared to 29% in placebo, mostly anal abscesses and proctalgia. Perianal abscesses occurred in 5% of the overall patients in both groups.

The long-term results (outcomes after 52 weeks) of the same trial were published in 2018.<sup>23</sup> The patients from the ADMIRE-CD study were followed up to 52 weeks and an additional MRI and a clinical evaluation were performed to check the same endpoints. Combined clinical and radiological remission was observed in 58/103 (56.3%) of the Darvadstrocel/Cx601 patients, as compared to 39/101 (38.6%) in the control group, with a delta of 17.7 points, 95% confidence interval: 4.2-31.2; p=0.010). Clinical remission (100% closure of baseline fistulas) after one year was observed in 59.2% in Darvadstrocel/Cx601 and 41.6% in placebo groups, respectively (p=0.013). Clinical response was observed in 66% and 55.4% in both groups, respectively

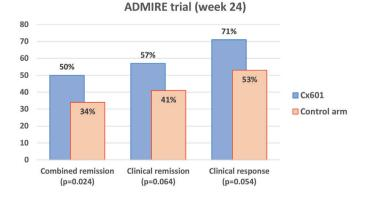

**Figure 2.** ADMIRE randomized trial results of efficacy at week 24 ADMIRE: Adipose Derived Mesenchymal Stem Cells for Induction of Remission in Perianal Fistulizing

(p=0.128). These findings are illustrated in Figure 3. Importantly, from the safety perspective, anal abscesses and fistulas were observed similarly between the groups in the 1-year analysis (33% of the active group and 29.4% in the placebo group). Serious abscesses/fistulas were observed in only 6.8% and 4.9% in both groups, respectively. The rates of withdrawal from the study due to adverse events were low between the groups, 8.7% and 8.8% respectively. No new safety signal in terms of new adverse events was observed in the additional 24 weeks of this long-term study.

A similar study is currently ongoing in the United States (Adult Allogeneic Expanded Adipose-Derived Stem Cells (eASC) for the Treatment of Complex Perianal Fistula(s) in Patients with Crohn's Disease-ADMIRE-CD-II) to demonstrate efficacy for a future approval of Darvadstrocel in America by the FDA (ADMIRE-CD-II trial, details available in clinicaltrials.gov). In Europe, a post-marketing registry entitled INSPIRE (design and implementation aspects of a registry of complex perianal fistulas in CD patients treated with Darvadstrocel) aims to establish a framework to capture real-world efficacy and safety data with this commercially available MSC product.<sup>63</sup> The registry is beginning to capture patients from different countries, and soon a more robust picture of patients who have undergone MSC local therapy will be available.

### Safety

The risk of infection and tumor is of major concern with the use of MSCs. Indeed, the safety issue has yet to be fully addressed before the treatment is officially approved for its use on CD. While toxicity remains the most important limit for hematopoietic stem cell therapy in CD patients, MSCs have shown a relatively higher safety profile.<sup>54</sup> Serious adverse events (SAE) requiring hospital admission are rare and are more probably related to intrinsic disease

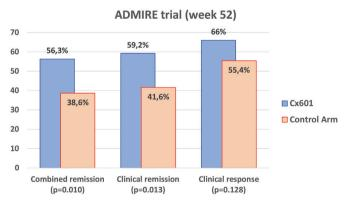

Figure 3. Long-term extension efficacy results of the ADMIRE randomized trial at week 52

ADMIRE: Adipose Derived Mesenchymal Stem Cells for Induction of Remission in Perianal Fistulizing activity. The studies that have been published to date indicate that administration of MSCs might prompt minor adverse events, such as perianal sepsis. Indeed, a relatively high rate of perianal sepsis has been reported by phase I-II trials.<sup>14,17,18</sup> In the latest phase III trial published by Panés et al.<sup>20</sup>, 68 patients (66%) in the treatment group and 66 (65%) in the control group developed AEs (adverse events), while SAEs were registered in 18 (17%) and in 14 (14%), respectively, the majority being anal abscess and proctalgia. In this study the rate of AEs and SAEs were comparable to the control groups. Arguably, the side effects have been interpreted as not directly related to MSC administration but rather to the procedure adopted for the fistula closure or preconditioning before MSC administration. Indeed a recent meta-analysis of comparative studies has shown no significant difference in AEs and SAEs when comparing MCS and non-MSC groups of patients.55

MSCs may show pro-tumorigenic impact in cancers, by inducing neoplastic cell proliferation and promoting angiogenesis.<sup>56,57</sup> To date, there are no reported cases of neoplasm developing after MCS perianal treatment. However, long-term follow up will clarify and strengthen this safety aspect.

## Practical Considerations When Administering Stem Cell Therapy

#### Step 1 - Antibiotic Prophylaxis and Treatment

Currently, the knowledge of the potential effects of antibiotics on MSCs viability and function is scarce. However, some *in vitro* and animal studies suggest the most frequently used antibiotics (benzyl-penicillin, flucloxacillin, cefuroxime and metronidazole) have not shown any detrimental effects on the stem cells, while gentamicin and vancomycin may downregulate the proliferation and differentiation activity of MSCs.<sup>1,2</sup> Interestingly, bone marrow MSCs are reported to be able to take up ciprofloxacin and release it to the tissues, which could further increase the antibacterial effect of the stem cell therapy.<sup>3,4</sup> Until new data becomes available, we recommend standard antibiotic prophylaxis prior to surgery. In case antibacterial treatment is necessary after cells are implanted, we recommend avoiding gentamicin and vancomycin, if other alternatives are available.

#### Step 2 - Anesthesia

Any anesthesia protocol may be chosen, taking into consideration that the surgical insult is minimized with this technique. However, local anesthesia should be used with caution, due to the possible direct cytotoxic effect of the most frequently used anaesthetics (amide-type: ropivacaine, lidocaine, bupivacaine, and mepivacaine) to the MSCs, described after *in vitro* exposure of the cells to each of the drugs.<sup>5</sup> Furthermore, it was found that local anesthesia could directly and indirectly affect the anti-inflammatory capacity of MSCs, by altering the microenvironment, and modulating macrophage inflammation and MSCs secretion.<sup>6</sup> As local anesthesia in anal surgery is rarely applied, and in most cases, in the form of a pudendal block, the contact of the injected cells with the local anesthetics is not expected to occur and thus the surgical protocol may not be changed substantially. Nevertheless, if not strictly necessary, we recommend local anesthesia should be avoided.

#### **STEP 3 - Surgical Preparation**

Alcoholic, hydrogen peroxide and povidone-iodine solutions should be avoided in surgical preparation due to their toxicity to the cells. Polyhexamethylene biguanide, octenidine dihydrochloride and chlorhexidine (non-alcoholic) solutions seem to have the optimal profile for this purpose.<sup>7,8</sup> We tend to simply use normal saline with baby shampoo so that the preparation will not interfere with cell viability.

#### **STEP 4 - Internal Fistula Orifice Location**

Internal orifice location and management are the keys to successful treatment of perianal fistulas. Surgeons often inject hydrogen peroxide solution through the external opening to identify the internal opening. However, when stem cells are to be applied, in order to avoid the cytotoxic effects of the hydrogen peroxide, other methods should be employed. Probes or pure saline solution are appropriate for this purpose.

#### STEP 5 - De-Epithelization of the Fistula Tract

Extensive debridement of the epithelization creates an appropriate wound bed for the cells by exposing healthy tissue. We perform a deep mechanical debridement (curettage), especially of the internal orifice. Curettage is the single most effective and recognized part of fistula treatment. Bleeding from the external and internal opening should be observed to assure adequate debridement.

#### STEP 6 - Cleaning of the Cavities and Fistula Tracts

The tracts are cleaned with saline solution in order to remove devitalized tissue debris following curettage.

#### **STEP 7 - Closure of the Internal Opening**

We believe this surgical act should not be very aggressive. The closure should be achieved by simple 2/0 absorbable suture. The stitch must include full thickness bites, and snug pressure. Smaller and tighter bites may tear the fibrotic tissue.

#### STEP 8 - Stem Cell Handling and Resuspension

Stem cell handling is critical. This is a biological, living drug that comes to the operating theatre in the form of several

transparent (usually glass) vials and can be stored for a very limited time (24 hours after reception). Usually, the concentration used is 5-10 million cells/mL. Vials of cells are transported at regulated temperatures and are viable for fixed periods of time. Cells should be gently re-suspended by soft swinging movements, with care to avoid vigorous shaking. MSCs are characterized by their capacity to adhere to plastic surfaces. They should be aspirated with a large bore needle, such as a 16G.

#### **STEP 9 - Stem Cell Injection**

We recommend a slow injection process (to avoid high cell friction and cell mortality) through a fine and long needle (e.g., Abocatt 22G; Terumo). Studies have shown that up to 26G bore size needles are suitable for injecting MSCs without changing the viability and functional capacity of the cells, even after three passes through the needle.<sup>9</sup> We recommend injecting at least half of the total dose in the tissues around the internal orifice or orifices. The other half should be injected through the external orifice into the fistula walls in parallel to the tract.

# Future perspectives of Stem Cell Therapy for Fistulas

Several unmet needs in the treatment of perianal CD with MSCs remains to be addressed. The most important issue is the presence of active proctitis during MSC administration. Perianal CD with associated variable grades of proctitis represents a relevant percentage of patients<sup>58,59</sup> that have been codified in the exclusion criteria of most trials. Indeed, one of the main issue in MSC administration remains to determine whether this treatment would be effective in the setting of active proctitis. Moreover, even though rarer, rectovaginal and enterocutaneous fistula patients have been excluded from the trials to date, and have limited treatment options. Thus, patients with these phenotypes may greatly benefit from MSC therapy.

The other crucial controversies regard the ideal cell dosage administration and the appropriate cellular delivery approach. In fact, no single cell dosage and administration procedure (direct injection, fibrin glue) has been consistently identified to date.<sup>60</sup> Once MSC administration becomes more mainstream, more widely available and, hopefully, cheaper preparation processes, and head-to-head comparison with standard therapy (including biologics and alternative surgical procedures) should be undertaken to validate the efficacy of this therapeutic approach. Furthermore, in order to overcome the issues noted and enhance the potential value of this treatment, the underlying mechanism with which MSCs promote tissue healing at the level of the fistula should be elucidated. Finally, studies addressing the impact of periodic MSCs administration are advocated to establish it as a maintenance therapy.

#### Conclusion

The management of perianal CD is controversial and currently used treatments have shown a relatively limited rate of success.<sup>61</sup> MSC administration retains a high potential value in the treatment of perianal CD. However, to date the procedure is considered as an alternative to standard medical therapy and supplementary surgical procedures.<sup>62</sup> Nonetheless, MSC administration is reported to be effective in inducing fistula healing but the mechanism promoting this healing is yet to be fully explored. Further studies are urgently required to determine the impact of MSC administration, and should also include complex fistulas with multiple fistula tracts, even in the presence of distal luminal disease. Of note, the lack of a widely accepted definition of fistula healing was problematic when we were comparing results of trials. Thus, a consensus definition of fistula healing should be created to further research into this promising therapeutic option for patients with perianal CD.

#### Peer-review: Internally peer-reviewed.

**Financial Disclosure:** The authors declared that this study received no financial support.

#### References

- Chaparro M, Zanotti C, Burgueño P, Vera I, Bermejo F, Marín-Jiménez I, Yela C, López P, Martín MD, Taxonera C, Botella B, Pajares R, Ponferrada A, Calvo M, Algaba A, Pérez L, Casis B, Maté J, Orofino J, Lara N, García-Losa M, Badia X, Gisbert JP. Health care costs of complex perianal fistula in Crohn's disease. Dig Dis Sci 2013;58:3400-3406.
- Aguilera-Castro L, Ferre-Aracil C, Garcia-Garcia-de-Paredes A, Rodriguezde-Santiago E, Lopez-Sanroman A. Management of complex perianal crohn's disease. Ann Gastroenterol 2017;30:33-44.
- Molendijk I, Nuij VJ, van der Meulen-de Jong AE, van der Woude CJ. Disappointing durable remission rates in complex Crohn's disease fistula. Inflamm Bowel Dis 2014;20:2022-2028.
- Schwartz DA, Loftus EV Jr, Tremaine WJ, Panaccione R, Harmsen WS, Zinsmeister AR, Sandborn WJ. The natural history of fistulizing Crohn's disease in Olmsted County, Minnesota. Gastroenterology 2002;122:875-880.
- Soltani A, Kaiser AM. Endorectal advancement flap for cryptoglandular or Crohn's fistula-in-ano. Dis Colon Rectum 2010;53:486-495.
- Steele SR, Kumar R, Feingold DL, Rafferty JL, Buie WD; Standards Practice Task Force of the American Society of Colon and Rectal Surgeons. Practice parameters for the management of perianal abscess and fistula-in-ano. Dis Colon Rectum 2011;54:1465-1474.
- Wolff BG, Culp CE, Beart RW Jr, Ilstrup DM, Ready RL. Anorectal Crohn's disease - A long-term perspective. Dis Colon Rectum 1985;28:709-711.
- Rius J, Nessim A, Nogueras JJ, Wexner SD. Gracilis Transposition in Complicated Perianal Fistula and Unhealed Perineal Wounds in Crohn's Disease. Eur J Surg 2000;166:218-222.

- Mizuno H, Zuk PA, Zhu M, Lorenz HP, Benhaim P, Hedrick MH. Myogenic differentiation by human processed lipoaspirate cells. Plast Reconstr Surg 2002;109:199-209.
- Zuk PA, Zhu M, Mizuno H, Huang J, Futrell JW, Katz AJ, Benhaim P, Lorenz HP, Hedrick MH. Multilineage cells from human adipose tissue: implications for cell-based therapies. Tissue Eng 2001;7:211-228.
- Parekkadan B, Milwid JM. Mesenchymal Stem Cells as Therapeutics. Annu Rev Biomed Eng 2010;12:87-117.
- Wu Y, Chen L, Scott PG, Tredget EE. Mesenchymal Stem Cells Enhance Wound Healing Through Differentiation and Angiogenesis. Stem Cells 200;25:2648-2659.
- 13. García-Olmo D, García-Arranz M, García LG, Cuellar ES, Blanco IF, Prianes LA, Montes JA, Pinto FL, Marcos DH, García-Sancho L. Autologous stem cell transplantation for treatment of rectovaginal fistula in perinatal Crohn's disease: A new cell-based therapy. Int J Colorectal Dis 2003;18:451-454.
- Lee WY, Park KJ, Cho YB, Yoon SN, Song KH, Kim DS, Jung SH, Kim M, Yoo HW, Kim I, Ha H, Yu CS. Autologous adipose tissue-derived stem cells treatment demonstrated favorable and sustainable therapeutic effect for crohn's fistula. Stem Cells 2013;31:2575-2581.
- Cho YB, Lee WY, Park KJ, Kim M, Yoo HW, Yu CS. Autologous adipose tissue-derived stem cells for the treatment of crohn's fistula: A phase I clinical study. Cell Transplant 2013;22:279-285.
- Dietz AB, Dozois EJ, Fletcher JG, Butler GW, Radel D, Lightner AL, Dave M, Friton J, Nair A, Camilleri ET, Dudakovic A, van Wijnen AJ, Faubion WA. Autologous Mesenchymal Stem Cells, Applied in a Bioabsorbable Matrix, for Treatment of Perianal Fistulas in Patients With Crohn's Disease. Gastroenterology 2017;153:59-62.
- García-Olmo D, García-Arranz M, Herreros D, Pascual I, Peiro C, Rodríguez-Montes JA. A phase I clinical trial of the treatment of crohn's fistula by adipose mesenchymal stem cell transplantation. Dis Colon Rectum 2005;48:1416-1423.
- Garcia-Olmo D, Herreros D, Pascual I, Pascual JA, Del-Valle E, Zorrilla J, De-La-Quintana P, Garcia-Arranz M, Pascual M. Expanded adiposederived stem cells for the treatment of complex perianal fistula: A phase ii clinical trial. Dis Colon Rectum 2009;52:79-86.
- Molendijk I, Bonsing BA, Roelofs H, Peeters KC, Wasser MN, Dijkstra G, van der Woude CJ, Duijvestein M, Veenendaal RA, Zwaginga JJ, Verspaget HW, Fibbe WE, van der Meulen-de Jong AE, Hommes DW. Allogeneic Bone Marrow - Derived Mesenchymal Stromal Cells Promote Healing of Refractory Perianal Fistulas in Patients With Crohn's Disease. Gastroenterology 2015;149:918-927.
- 20. Panés J, García-Olmo D, Van Assche G, Colombel JF, Reinisch W, Baumgart DC, Dignass A, Nachury M, Ferrante M, Kazemi-Shirazi L, Grimaud JC, de la Portilla F, Goldin E, Richard MP, Leselbaum A, Danese S; ADMIRE CD Study Group Collaborators. Expanded allogeneic adiposederived mesenchymal stem cells (Cx601) for complex perianal fistulas in Crohn's disease: a phase 3 randomised, double-blind controlled trial. Lancet 2016;388:1281-1290.
- Cho YB, Park KJ, Yoon SN, Song KH, Kim DS, Jung SH, Kim M, Jeong HY, Yu CS. Long-Term Results of Adipose-Derived Stem Cell Therapy for the Treatment of Crohn's Fistula. Stem Cells Transl Med 2015;4:532-537.
- 22. Ciccocioppo R, Bernardo ME, Sgarella A, Maccario R, Avanzini MA, Ubezio C, Minelli A, Alvisi C, Vanoli A, Calliada F, Dionigi P, Perotti C, Locatelli F, Corazza GR. Autologous bone marrow-derived mesenchymal stromal cells in the treatment of fistulising Crohn's disease. Gut 2011;60:788-798.
- 23. Panés J, García-Olmo D, Van Assche G, Colombel JF, Reinisch W, Baumgart DC, Dignass A, Nachury M, Ferrante M, Kazemi-Shirazi L, Grimaud JC, de la Portilla F, Goldin E, Richard MP, Diez MC, Tagarro I, Leselbaum A, Danese S; ADMIRE CD Study Group Collaborators. Longterm Efficacy and Safety of Stem Cell Therapy (Cx601) for Complex Perianal Fistulas in Patients With Crohn's Disease. Gastroenterology 2018;154:1334-1342.

- Toma JG, Akhavan M, Fernandes KJ, Barnabé-Heider F, Sadikot A, Kaplan DR, Miller FD. Isolation of multipotent adult stem cells from the dermis of mammalian skin. Nat Cell Biol 2001;3:778-784.
- Wang HS, Hung SC, Peng ST, Huang CC, Wei HM, Guo YJ, Fu YS, Lai MC, Chen CC. Mesenchymal stem cells in the Wharton's jelly of the human umbilical cord. Stem Cells 2004;22:1330-1337.
- 26. Yoshimura K, Shigeura T, Matsumoto D, Sato T, Takaki Y, Aiba-Kojima E, Sato K, Inoue K, Nagase T, Koshima I, Gonda K. Characterization of freshly isolated and cultured cells derived from the fatty and fluid portions of liposuction aspirates. J Cell Physiol 2006;208:64-76.
- 27. Le Blanc K, Frassoni F, Ball L, Locatelli F, Roelofs H, Lewis I, Lanino E, Sundberg B, Bernardo ME, Remberger M, Dini G, Egeler RM, Bacigalupo A, Fibbe W, Ringdén O; Developmental Committee of the European Group for Blood and Marrow Transplantation. Mesenchymal stem cells for treatment of steroid-resistant, severe, acute graft-versus-host disease: a phase II study. Lancet 2008;371:1579-1586.
- Ryan JM, Barry FP, Murphy JM, Mahon BP. Mesenchymal stem cells avoid allogeneic rejection. J Inflamm (Lond) 2005;2:8.
- 29. Sun L, Wang D, Liang J, Zhang H, Feng X, Wang H, Hua B, Liu B, Ye S, Hu X, Xu W, Zeng X, Hou Y, Gilkeson GS, Silver RM, Lu L, Shi S. Umbilical cord mesenchymal stem cell transplantation in severe and refractory systemic lupus erythematosus. Arthritis Rheum 2010;62:2467-2475.
- Lee RH, Pulin AA, Seo MJ, Kota DJ, Ylostalo J, Larson BL, Semprun-Prieto L, Delafontaine P, Prockop DJ. Intravenous hMSCs Improve Myocardial Infarction in Mice because Cells Embolized in Lung Are Activated to Secrete the Anti-inflammatory Protein TSG-6. Cell Stem Cell 2009;5:54-63.
- Yamout B, Hourani R, Salti H, Barada W, El-Hajj T, Al-Kutoubi A, Herlopian A, Baz EK, Mahfouz R, Khalil-Hamdan R, Kreidieh NM, El-Sabban M, Bazarbachi A. Bone marrow mesenchymal stem cell transplantation in patients with multiple sclerosis: A pilot study. J Neuroimmunol 2010;227:185-189.
- Gharibi T, Ahmadi M, Seyfizadeh N, Jadidi-Niaragh F, Yousefi M. Immunomodulatory characteristics of mesenchymal stem cells and their role in the treatment of multiple sclerosis. Cell Immunol 2015;293:113-121.
- 33. Kimbrel EA, Kouris NA, Yavanian GJ, Chu J, Qin Y, Chan A, Singh RP, McCurdy D, Gordon L, Levinson RD, Lanza R. Mesenchymal Stem Cell Population Derived from Human Pluripotent Stem Cells Displays Potent Immunomodulatory and Therapeutic Properties. Stem Cells Dev 2014;23:1611-1624.
- Nauta AJ, Fibbe WE. Immunomodulatory properties of mesenchymal stromal cells. Blood 2007;110:3499-3506.
- Dai W, Hale SL, Martin BJ, Kuang JQ, Dow JS, Wold LE, Kloner RA. Allogeneic mesenchymal stem cell transplantation in postinfarcted rat myocardium: Short- and long-term effects. Circulation 2005;112:214-223.
- Ryan JM, Barry F, Murphy JM, Mahon BP. Interferon-γ does not break, but promotes the immunosuppressive capacity of adult human mesenchymal stem cells. Clin Exp Immunol 2007;149:353-363.
- Meisel R, Zibert A, Laryea M, Göbel U, Däubener W, Dilloo D. Human bone marrow stromal cells inhibit allogeneic T-cell responses by indoleamine 2,3-dioxygenase-mediated tryptophan degradation. Blood 2004;103:4619-4621.
- Horton JA, Hudak KE, Chung EJ, White AO, Scroggins BT, Burkeen JF, Citrin DE. Mesenchymal stem cells inhibit cutaneous radiation-induced fibrosis by suppressing chronic inflammation. Stem Cells 2013;31:2231-2241.
- 39. Bartholomew A, Sturgeon C, Siatskas M, Ferrer K, McIntosh K, Patil S, Hardy W, Devine S, Ucker D, Deans R, Moseley A, Hoffman R. Mesenchymal stem cells suppress lymphocyte proliferation in vitro and prolong skin graft survival in vivo. Exp Hematol 2002;30:42-48.
- Uccelli A, Moretta L, Pistoia V. Mesenchymal stem cells in health and disease. Nat Rev Immunol 2008;8:726-736.

- Chamberlain G, Fox J, Ashton B, Middleton J. Concise Review: Mesenchymal Stem Cells: Their Phenotype, Differentiation Capacity, Immunological Features, and Potential for Homing. Stem Cells 2007;25:2739-2749.
- English K. Mechanisms of mesenchymal stromal cell immunomodulation. Immunol Cell Biol 2013;91:19-26.
- Mayne CG, Williams CB. Induced and natural regulatory T cells in the development of inflammatory bowel disease. Inflamm Bowel Dis 2013;19:1772-1788.
- 44. Sakaguchi S. Naturally arising Foxp3-expressing CD25+ CD4+ regulatory T cells in immunological tolerance to self and non-self. Nat Immunol 2005;6:345-352.
- 45. Ponte AL, Marais E, Gallay N, Langonné A, Delorme B, Hérault O, Charbord P, Domenech J. The In Vitro Migration Capacity of Human Bone Marrow Mesenchymal Stem Cells: Comparison of Chemokine and Growth Factor Chemotactic Activities. Stem Cells 2007;25:1737-1745.
- Salem HK, Thiemermann C. Mesenchymal stromal cells: Current understanding and clinical status. Stem Cells 2010;28:585-596.
- Sohni A, Verfaillie CM. Mesenchymal Stem Cells Migration Homing and Tracking. Stem Cells Int. 2013;2013:130763.
- McMullen K, Hicks TC, Ray JE, Gathright JB, Timmcke AE. Complications associated with ileal pouch-anal anastomosis. World J Surg 1991;15:763-766.
- Ma S, Xie N, Li W, Yuan B, Shi Y, Wang. Immunobiology of mesenchymal stem cells. Cell Death Differ 2014;21:216-225.
- Augello A, Kurth TB, de Bari C. Mesenchymal stem cells: A perspective from in vitro cultures to in vivo migration and niches. Eur Cells Mater 2010;20:121-133.
- Scott LJ. Darvadstrocel: A Review in Treatment-Refractory Complex Perianal Fistulas in Crohn's Disease. BioDrugs 2018;32:627-634.
- Qiu Y, Li MY, Feng T, Feng R, Mao R, Chen BL, He Y, Zeng ZR, Zhang SH, Chen MH. Systematic review with meta-analysis: the efficacy and safety of stem cell therapy for Crohn's disease. Stem Cell Res Ther 2017;8:136.

- Lightner AL, Wang Z, Zubair AC, Dozois EJ. A systematic review and metaanalysis of mesenchymal stem cell injections for the treatment of perianal Crohn's disease: Progress made and future directions. Dis Colon Rectum 2018;61:629-640.
- Huang WH, Chang MC, Tsai KS, Hung MC, Chen HL, Hung SC. Mesenchymal stem cells promote growth and angiogenesis of tumors in mice. Oncogene 2013;32:4343-4354.
- Tsai KS, Yang SH, Lei YP, Tsai CC, Chen HW, Hsu CY, Chen LL, Wang HW, Miller SA, Chiou SH, Hung MC, Hung SC. Mesenchymal stem cells promote formation of colorectal tumors in mice. Gastroenterology 2011;141:1046-4056.
- Hellers G, Bergstrand O, Ewerth S, Holmström B. Occurrence and outcome after primary treatment of anal fistulae in Crohn's disease. Gut 1980;21:525-527.
- 57. Fields S, Rosainz L, Korelitz BI, Panagopoulos G, Schneider J. Rectal strictures in Crohn's disease and coexisting perirectal complications. Inflamm Bowel Dis 2008;14:29-31.
- Molendijk I, van der Meulen-de Jong AE, Verspaget HW, Veenendaal RA, Hommes DW, Bonsing BA, Peeters KCMJ. Standardization of mesenchymal stromal cell therapy for perianal fistulizing Crohn's disease. Eur J Gastroenterol Hepatol 2018,30:1148-1154.
- Kelley KA, Kaur T, Tsikitis VL. Perianal Crohn's disease: Challenges and solutions. Clin Exp. Gastroenterol 2017;10:39-46.
- 60. Lightner AL, Faubion WA. Mesenchymal stem cell injections for the treatment of perianal crohn's disease: What we have accomplished and what we still need to do. J Crohns Colitis 2017;11:1267-1276.
- 61. Zmora O, Panés J, Drohan C, et al. INSPIRE: design and implementation aspects of a registry of complex perianal fistulas in Crohn's disease patients treated with darvadstrocel ECCO congress 2019, Copenhagen, Denmark. Poster presentation P491.
- 62. Alofisel (darvadstrocel) Assessment report. European Medicines Agency (EMA), December 2017) <www.ema.europa.eu>