Coexisting Primary Malignant Lymphoma and Adenocarcinoma of the Intestinal Tract

Intestinal Kanalın Eş Zamanlı Primer Malign Lenfoma ve Adenokarsinomu

Ali Ezer, Alper Parlakgümüş

Başkent University Adana Application and Research Center, Clinic of General Surgery, Adana, Turkey

Keywords: Malignant lymphoma, adenocarcinoma, intestinal tract, coexistence Anahtar Kelimeler: Malign lenfoma, adenolarsinom, intestinal kanal, eş zamanlı

Dear Editor;

Synchronous occurrence of malignant lymphoma and carcinoma, both located in the intestinal tract is unusual.¹ We present an unusual case of synchronous adenocarcinoma of the sigmoid colon and T-cell lymphoma of the terminal ileum with involvement of the regional lymph nodes.

An 88-year-old woman was admitted to the hospital with anorexia and weight loss. Abdominal computed tomography revealed wall thickening surrounding the terminal ileum (Figure 1a). Also splenomegaly and splenic multiple hypodens lesions and lymphadenopathies in thorax and abdomen were detected. Colonoscopy revealed ulcerated mass in both terminal ileum and sigmoid colon (Figure 1b, 1c). Adenocarcinoma in the sigmoid colon and diffuse large B cell lymphoma in the terminal ileum were detected on permenant pathology report. In the exploration, there was a massive lesion occluding the terminal ileal lumen adherent to the abdominal wall (Figure 1d). The patient underwent sigmoid colon and ileocecal resection. Lymph node metastasis was detected in 24 lymph nodes in the ileocecal resection material. Fifteen lymph nodes were negative in sigmoid colon resection (T3N0). The patient was discharged without any problems on the post-operative 6th day. Chemotherapy for lymphoma was initiated by medical oncologist.

Approximately 2-7% of colorectal carcinomas present with synchronous or metachronous tumors.² Synchronous colonic carcinoma and lymphoma in the same patient is a rare occurrence. Probability was estimated at 0.0002%.³ Lee et al.1 consider that old age and decreased immunity may be the risk factors for coexisting primary malignant lymphoma and colon adenocarcinoma in one patient. Cornes⁴ reported that coexisting adenocarcinomas either ocur synchronously or follow, but never precede lymphoma. In addition, the current lymphoma extended systemically and occupied the regional lymph node, thus suggesting that lymphoma preceded the adenocarcinoma and was predominant. Malignant lymphoma was clinically dominant in the current case and the initial systemic chemotherapy was directed against malignant lymphoma.

Ethics

Peer-review: Internally peer-reviewed.

Authorship Contributions

Surgical and Medical Practices: A.E., Concept: A.P., Design: A.E., Data Collection or Processing: A.E., Analysis or Interpretation: A.P., Literature Search: A.E., Writing: A.P.

Conflict of Interest: No conflict of interest was declared by the authors.

Financial Disclosure: The authors declared that this study received no financial support.



Address for Correspondence/Yazışma Adresi: Alper Parlakgümüş MD

Başkent University Adana Application and Research Center, Clinic of General Surgery, Adana, Turkey Phone: +90 322 327 27 27 E meile and the search Center, Clinic of General Surgery, Adana, Turkey Phone: +90 322 327 27 27 E-mail: aparlakgumus@yahoo.com ORCID ID: orcid.org/0000-0002-7922-2794

Received/Geliş Tarihi: 15.08.2017 Accepted/Kabul Tarihi: 17.08.2017

©Copyright 2017 by Turkish Society of Colon and Rectal Surgery Turkish Journal of Colorectal Disease published by Galenos Publishing House

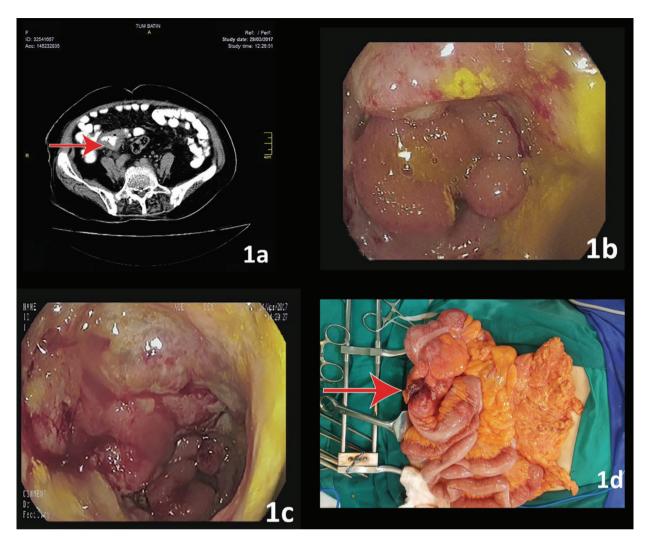

Figure 1. a) Abdominal computed tomography revealing the wall thickening surrounding the terminal ileum (red arrow), b) Colonoscopy revealing ulcerated mass in sigmoid colon, d) Massive lesion occluding the terminal ileal lumen adherent to the abdominal wall (red arrow)

References

- Lee DY, Hong SW, Chang YG, Lee WY, Lee B, Kang YK. Synchronous T-cell lymphoma in patient with colon cancer: a case report. J Korean Surg Soc 2012;83:60-64.
- 2. Ekelund GR, Pihl B. Multiple carcinomas of the colon and rectum. Cancer 1974;33:1630-1634.
- Barron BA, Localio SA. A statistical note on the association of colorectal cancer and lymphoma. Am J Epidemiol 1976;104:517-522.
- 4. Cornes JS. Multiple primary cancers: primary malignant lymphomas and carcinomas of the intestinal tract in the same patient. J Clin Pathol 1960;13:483-489.